TRANSPLACENTAL DIGOXIN TREATMENT IN PRENATAL CARDIAC PROBLEMS IN SINGLETON PREGNANCIES - META ANALYSIS (BASED ON LITERATURE: 1992-2015)



Authors:

Iwona Strzelecka^{1,2}, Maria Respondek-Liberska^{2,3}, Maciej Słodki^{3,4}, Katarzyna Zych-Krekora², Bettina Cuneo⁵

1. Medical University of Lodz, Department of Embryology and Histology 2. Department of Diagnoses and Prevention Fetal Malformations, Medical University of Lodz, Poland, 3. Department of Prenatal Cardiology, Polish Mother's Memorial Hospital Research Institute, Lodz, Poland, 4. Faculty of Health Sciences. The State University of Applied Sciences in Plock, Poland 5. Heart Institute, Department of Pediatrics Children's Hospital Colorado and the University of Colorado School of Medicine, Aurora CO USA

> Prenat Cardio 2016 Jan; 6(1):67-74 DOI: 10.1515/pcard-2016-0009

Abstract

Based on fourteen case reports from various centres from 1992–2015 and three original studies in 2006–2011, 122 fetuses were subjected to analysis. In these reports, transplacental digoxin treatment was administered to different cardiac anomalies such as SVT, Ebstein's anomaly, critical AS, absent pulmonary valve syndrome, complete heart block, in foetuses with aneurysm/diverticulum of LV, in tricuspid atresia or dysplasia, rhabdomyoma, pulmonary atresia, HLHS with fibroelastosis, in TTTS and in extracardiac anomalies such as atriovenous malformation or sacrococcygeal teratoma. There was no statistical difference to suggest (Chi-square test) that digoxin was more efficient to control fetal arrhythmias than fetal congestive heart failure in nonarrhythmic patients.

Conclusions: Foetal cardiac insufficiency may appear due to different reasons (in normal heart anatomy or in heart defects, in normal sinus rhythm or due to foetal arrhythmias: tachycardias or severe bradycardia) and may be a cause of intrauterine demise. So far, we do not have strong evidence that digoxin treatment may prevent foetal death or prematurity. More research is needed to ascertain if the prolonging of pregnancy resulted from digoxin treatment or if improvement in foetal circulatory insufficiency was influenced by spontaneous regression of foetal cardiac symptoms.

Key words: Digoxin, fetus treatment, cardiac arrhythmia, fetal oedema.

INTRODUCTION

Digoxin, a purified cardiac glycoside derived from digitoxin extracted from the woolly foxglove (Digitalis kabata) purple foxglove (Digitalis purpurea), has strong inotropic and chronotropic effects on The positive the heart. inotropic activity increases

the stroke and minute volume, while the negative chronotropic action slows the cardiac rhythm, which results from direct action of digoxin on the sinus node and stimulation of the centres of the vagus nerve. The primary indication for digoxin was to improve disorders of circulatory hemodynamics.¹ Digitalis glycosides are among the oldest drugs used in cardiology .Today, digoxin is occasionally used in the treatment of atrial fibrillation, atrial flutter and congestive heart failure that cannot be controlled by other medication. Currently, the general use of digoxin has been curtailed because of difficulties in efficient dosing, as well as the availability

How to cite this article:

Strzelecka I, Respondek-Liberska M, Stodki M, Zych-Krekora K, Cuneo B. Transplacental digoxin treatment in prenatal cardiac problems in singleton pregnancies - meta analysis (based on literature: 1992-2015). Prenat Cardio 2016; 6(1):67-74 of newer and more effective drugs in paediatrics and adult cardiology.

Digoxin side effects are mainly cardiac arrhythmias, observed in about 20% of patients (A-V blocks type I, II and III AV, ventricular or supraventricular extrasystoles². Other symptoms of side effects are gastrointestinal symptoms

(nosea, vomiting) and CNS disturbances (blurred vision). Because there is usually a small difference between the treatment dose and toxic dose, it is very easy to overdose the patient or to give subtherapeutic doses. Thus, close monitoring of plasma levels of digoxin and of the electrocardiogram are necessary.

In obstetrics, the transplacental treatment in healthy pregnant women with digoxin has been used for the management of prenatal cardiology for many years.^{3,4,5,6,7,8,910,11,12,13,14,15,16}. Probably because of an increased blood volume in the third trimester of pregnancy and possibly other mechanisms, no side

2016 JAN; 6(1):67-74

Year	Author	Cardiac diagnosis	Transplacental Digoxin / time	Symptoms before	Results	Delivery	Newborn's condition		Neonatal /infant Follow-up
			of treatment	treatment					•
1992	Ishikawa S	Complete	10 weeks	,		CS	Stable		Implantation of
	& co.	heart block (CHB) + AVC		Poor contractility of heart muscle		33 week	(Baby girl)		stimulator
		and circular		Pericardial					
		insufficiency		effusion					
1997	Koike I & co. 4	Ebstein S with	6 weeks	Fetus oedema		CS	Severe		Death of the sick
		generalised	0		regression	33 week	001010	new	born 22 hours after
		oedema of one			3				e birth. The healthy
		of monozygotic							twin survived
		twins							
1998	Hsieh I & co. ⁵	Ebstein S with	6 weeks. +	Fetus oedema	Gradual	Vaginal	Severe		Postnatal treatment
		generalised	Continuation	Congestive	improvement:	38 week.			n Digoxin continued
		oedema	after birth	Heart Failure				and	gradually stopped
				Cardiomegaly	-				
		0		TR			0		
2000	Brakley KJ &	Complete heart	7 weeks	Fetus oedema	-	CS	Stable		he age of 8-month- HR 45min without
	Co. ⁶	block (CHB) with oedema			the oedema	37 week		010	
		with bedefina			regressed				stimulator and medications
2006	Respondek-	SVT >200/min		J			*	data i	presented in table 4
2000	Liberska M. &	001 2200/1111						uutu j	
	Co. 7								
2008	Dhaval	Congestive	<u>u</u>				*	data i	presented in table 2
	Huhta J &	heart failure							
	Co. ⁸								
2008	Radzymińska-	Critical artery	+	Cardiomegaly	Improvement of	CS	Ва	lloon	At the age of 2
	Chruściel B. &	stenosis		Circulation	the circulation		valvulop	lasty	months general
	Co. ⁹			insufficiency	efficiency		after del	ivery	good condition
2008	Pradhanl &	Isolated	5 weeks	Cardiac	Sinus rhythm	Vaginal	S	table	
	Co. ¹⁰	congenital		arrhythmia,	within 48 hours	38 weeks			
		diverticulum of		ectopia of					
		LV + Cardiac		ventricles					
		arrhythmia							
2010	Śliwa J &	Ebstein	12 weeks	HA/CA 0.62	HA/CA 0.5	CS			Death – 8 th day of
2010	Co. ¹¹	syndrome		CVPS 5/10	CVPS 7/10	00			postnatal life (no
		eynaronno		SF RA 0%	SF RA 11%				cardiac surgery)
				SF RV 18%	SF RV 28%				gg,
				Oxygen test -	Oxygen test –				
				negative	positive				
2011		SVT oedema	7 weeks		Oedema	CS			Improvement of
	Sokol V &			of pregnancy	reduction, sinus	36.6	S	table	the newborn's
0011	Co. ¹²				rhythm	week			condition
2011	Jaegii ET & Co. ¹³	SVT + atrial					Ŷ	data j	presented in table 3
2013	Hirose A, I &	flutter (AF) LV aneurysm,	10 weeks	Severe fetus	Oedema	CS	C	table	Aneurysm
2013	Co. ¹⁴	Generalised	TO WEEKS	oedema with	regression	33	3	ເລນເຮ	resection ion 10 th
	00.	oedema		pericardial	regression	week			hour of life
		oodonna		effusion and		WOOK			
				ascites					
2014	Dayton JD &	SVT	1-2 weeks	SVT	Sinus rhythm	2 CS	S	table	No side effects of
	Co. ¹⁵			_	,	1 TOP		-	treatment
								_	
2015	DeJong S I &	Arrhythmia	10 weeks	Cardiac	Gradual		Very	good	
	Co. ¹⁶			arrhythmia	improvement of				
	00.			-	heart rhythm				

Table 1. Data from the 11 case reports published in years 1992 to 2015 and three oryginal studies

No	Group	First CVPS	Diagnosis	Time of starting the treatment with digoxin (week)	Time of death or labour (weeks)	Time of treatment with digoxin (weeks)	Digoxin concentration in maternal blood (ng/dl)	Change in result of CVPS	CVPS at the labour or death	Result	Type of taken intervention
1	3	≤5	Fetus oedema, Cystic hygroma Turner S	26	29.5	3.5	2.3	-1	5	Intrauterine death	None
2	2	6-7	Fetus oedema. Sacrococcygeal teratoma	29	30	1	1.8	1	6	Alive birth (AB)	None
3	2	6-7	Fetus oedema. Ebstein's S	31	36.2	5.2	1.5	-1	6	AB	Closure of ductus arteriousus
4	1	8-9	Fetus oedema. Tof F+ no pulmonary valve	23	38	15	2.1	1	9	AB	Cardiac surgery
5	3	≤5	Fetus oedema, critical AS tricuspid valve dysplasia	28	34	3	1.4	1	4	Intrauterine death	No
6	2	6-7	Recipient in TTTS	24.5	29	5	1.5	0	6	AB	No
7	3	≤5	Fetus oedema, cardiomyopathy	26	29	3	Very good	0	2	Intrauterine death	
8	1	8-9	Rhabdomyoma subaortal	31	36.5	5	2.1	1	9	AB	Tumour resection
9	2	6-7	Fetus oedema, critical AS, MR	30	35	4	1.8	-1	6	AB	In utero balloon valvuloplasty + neonatal Norwood's procedure
10	2	6-7	Critical artery stenosis	31	38	6	0.8	0	7	AB	In utero, balloon valvuloplasty + after birth valvuloplasty + , Ross-Kono's surgery
11	1	8-9	Fallot's tetralogy, no lung vlave	29	36	6	Very good	0	7	AB	Surgery
12	1	8-9	Fetus oedema, recipient in TTTS	25	33	7	1.7	0	7	AB	None
13	2	6-7	Fetus oedema, critical AS	25	38	4	1.7	1	9	AB	In utero valvuloplasty + neonatal Norwood's surgery + modified Blalock- Taussig shunt + , Glenn surgery
14	2	6-7	Fetus oedema, critical AS, tricuspid valve dysplasia	33	34	4	0.4	-1	7	AB	Balloon valvuloplasty after the birth, closure of arterial duct
15	2	6-7	Arteriovenous malformation in OUN	34	38	4	1.6	1	8	None	None
16	1	8-9	Recipient in TTTS	29.5	34	7	0.9	0	9	AB	None
17	3	≤5	Fetus oedema, critical artery stenosis	25	37	13	1.4	2	7	AB	In utero balloon valvuloplasty + valvuloplasty after birth
18	2	6-7	Ebstein's anomaly	32	36	4	1.4	1	6	AB	Newborn's death

Table 2 (part 1). Data from Dhaval & Huhta and co8 : retrospective analysis of transplancental digoxin treatment of the congestive heart failure without fetal arrhythmia in 28 fetuses.

No	Group	First CVPS	Diagnosis	Time of starting the treatment with digoxin (week)	Time of death or labour (weeks)	Time of treatment with digoxin (weeks)	Digoxin concentration in maternal blood (ng/dl)	Change in result of CVPS	CVPS at the labour or death	Result	Type of taken intervention
19	2	6-7	Ebstein's anomaly	25	33	7	2.4	1	6	AB	None, newborn's death
20	1	8-9	Recipient in TTTS	27	34	7	1.4	1	9	AB	None
21	3	≤5	No pulmonary valve	20	29	9	2.2	1	3	AB	None, newborn's death
22	2	6-7	Fallot's tetralogy, no pulmonary valve	21	In utero		2.4	1		In utero	In utero
23	2	6-7	Critical AS	20	38.5	18.5	0.5	2	8	AB	Norwood's operation, POD
24	3	≤5	Tricuspid atresia + TGA + PR	37.5	40	2.5	Very good	1	7	AB	
25	3	≤5	Fetus oedema, tricuspid valve dysplasia	27	36	9	1.2	1	7	AB	Balloon pulmonary valvuloplasty after birth
26	3	≤5	Fetus oedema, HLHS, endocardial fibroelastosis	21	38	17	Not applicabe	3	8	AB	Norwood's operation, POD
27	3	≤5	Fetus oedema, PV atresia, no VSD	28	28.5	0.5	3	0	3	IUD	
28	2	6-7	Donor TTTS	21	In utero		1.1	2		In utero	In utero

Table 2 (part 2). Data from Dhaval & Huhta and co8 : retrospective analysis of transplancental digoxin treatment of the congestive heart failure without fetal arrhythmia in 28 fetuses.

effects from digoxin affected majority of pregnant women, whereas an improvement of foetal hemodynamics was usually observed.

The literature about the use of digoxin during pregnancy is somewhat limited and there is no exhaustive analysis that directly answers questions about foetal hemodynamic improvement resulting from transplacental treatment with digoxin or spontaneous regression of earlier observed disorders.

MATERIALS AND METHODS

Fourteen case reports from various centres in the USA, Japan, Poland and Croatia during 1992–2015 (Table 1)

and three original studies in 2006–2011 (Tables 2, 3 and 4) were subjected to our analysis.^{7,8,13} In these reports, transplacental digoxin treatment was administered to different cardiac anomalies accompanied by generalised foetal oedemas, cardiac arrhythmia, cardiac insufficiency (Table 1). For statistical analysis Chi-square test was used to analyse was digoxin more efficient to control fetal arrhythmias or fetal congestive heart failure?

DISCUSSION

Although Digitalis parviflora was used by medical doctors in 16th and 17th centuries, the publication, entitled "An Account of the Foxglove and some of its Medical

Year	Author	Cardiac diagnosis	Transplacental Digoxin / time of treatment	Symptoms before treatment	Prenatal Results	Delivery	Newborn condition	Neonatal /infant Follow-up
2011	Jaegii ET & Co. ¹³	atrial	24 fetuses means 50 days (min 12–max 143) SVT in case of and 23 days (2–98) in case of AF	Broken or continuous arrhythmia, fetus oedema	Postive result STV or heart block NHA 13 and 10 (AF)	No data	No side effects of the treatment	Improvement of the condition of the 23 fetuses and 1 neonatal death

Table 3. Data from Jaeggi ET and co13. : Comparison of Transplacental Treatment of Fetal Supraventricular Tachyarrhythmias with Digoxin: Results of a Nonrandomized Multicenter Study: 24 fetuses .

Year	Author	Cardiac diagnosis	Transplacental Digoxin / time of treatment	Symptoms before treatment	Prenatal Results	Delivery		Neonatal /infant Follow-up
2006	Respondek- Liberska M. & Co. ⁷	SVT >200/min	4 weeks	SVT	Sinus rhythm	CS 63%-	No side effects of the treatment	Positive effect during fetal life - 44 Persistent SVT 7 fetuses/ neonates Deaths 8 fetuses

Table 4. Data from Respondek-Liberska M. and co.: Outcome 59 fetuses with Tachyarrhythmias >200/min - Bicenter Łódź Study (with transplacental Digoxin)

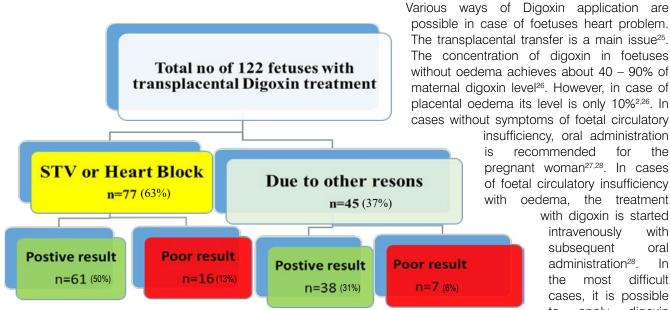

The transplacental transfer is a main issue²⁵. The concentration of digoxin in foetuses without oedema achieves about 40 - 90% of maternal digoxin level²⁶. However, in case of placental oedema its level is only 10%^{2,26}. In cases without symptoms of foetal circulatory insufficiency, oral administration

recommended for the pregnant woman^{27,28}. In cases of foetal circulatory insufficiency with oedema, the treatment

with digoxin is started intravenously with subsequent oral administration28. In the most difficult cases, it is possible digoxin to apply directly to the foetus: via the umbilical intramuscularly. vein.

Figure 1. Total no of 122 fetuses with transplacental digoxin treatment(cases selected from the literature), the statistical analysis by Chi-squre for 1 degree of freedom = 23,672 it gives df1p < 0,001. (For STV Heart Block Chi-squre = 13,149 it gives $df1\p<0,001$; Due to other reasons Chi2 = 10,677 it gives $df1\p=0,001$).

Uses", by the physician William Withering in 1785 is generally credited as marking the breakthrough of its use^{2,17}. Since the original report, cleaner preparations were developed and the purified compound was achieved in 1930. The foxglove has been saving lives of cardiac patients for more than 200 years. Today, despite significant side effects, digoxin still occupies a significant position in pharmacotherapy of heart diseases, however its application in cardiology has been reduced significantly¹⁸. At present, it is used mainly in monitoring the fast rhythm in persistent atrial fibrillation and in some cases of circulatory insufficiency.

The pioneers of the transplacental treatment of foetuses with digoxin were Kerenyi and Kleinman. In 1980 Kerenyi described treatment with digoxin in foetuses with SVT¹⁹, and in 1982 Kleinman published a case of a foetus with oedema caused by SVT and successful treatment with digoxin²⁰. At present, it is assumed that the type of supraventricular contraction plays the most important role in the choice of anti-arrhythmia medication. Jaeggi and co-workers in 1998 and Fouron in 2000 commenced the new era in prenatal SVT treatment based on the selection of the medicine depending on the type of arrhythmias^{21,22}. In this review we analyzed the reports focusing on singleton pregnancies, but DeLia and Arabin published about digoxin in twin transfusion syndrome as an addition to laser resulting in foetal improvement^{23, 24}.

intraperitoneally, to the amniotic fluid or to the heart ^{29,30,31,32,37}. It is assumed that the digoxin level in maternal serum should be about 2-2.5 ng/dL which is usually difficult to achieve and in 2-3 weeks of maternal digoxin treatment even lower level seems to be effective. Also maternal clinical condition and maternal ECG (prolongation of PR, QT, repolarisation, arrhythmias). are important.

The laboratory methods of serum digoxin assessment might be another problem as well as digoxin level in umbilical neonatal cord. In majority of the publications this was never mentioned.

Thus far, the international standards for prenatal treatment of foetal tachyarrhythmia have not been strictly unified. In Poland, the treatment of this group of arrhythmias is indicated in the Recommendations of Polish Gynaecology Association since 2006³³, which are in agreement with the experiences of Polish Foetal Cardiologists^{34,35}.

Apart from foetal arrhythmias, digoxin may be used for foetuses with congestive heart failure, which might be due to different pathogenetic mechanisms:

· Ventricular diastolic overload (in the course of valvular incompetence, ventricular shunt)

- Ventricular systolic overload (in the course of arterial pulmonary and systemic hypertension, aortic or pulmonary stenosis)
- Myocardial dysfunction due to myocarditis or cardiomyopathy

In the publications about prenatal digoxin treatment, majority of information concern SVT ^{7, 12, 13, 14, 15, 16, 19, 20, 21, 22, 26, 28, 29, 30, 31, 32, 34, 35, 38, 39, 40, 41. Digoxin treatment in cases other than SVT was applied in such abnormalities as: in foetuses with Ebstein's anomaly, critical AS, absent pulmonary valve syndrome, complete heart block, in foetuses with aneurysm/diverticulum of left ventricle, in tricuspid atresia or dysplasia, rhabdomyoma, pulmonary atresia, HLHS with fibroelastosis, in twin twin transfusion syndrome and in extracardiac anomalies such as atriovenous malformation or sacrococcygeal teratoma ^{4,5,6,8,9,10,11,23,24, 37,42}.}

Digoxin was applied several weeks, rather than days: from 6 up to 10 weeks. Regression of oedema and / or normalisation of foetal heart rhythm were observed. The published literature^{9,21,22,27,35,36,37} suggests that despite the reduction of digoxin use in adult cardiology, its use in prenatal cardiology is still important, despite problems of monitoring maternal and fetal heart response.

Digoxin serum level includs both free and serum proteinbound drug. Approximately 20% of digoxin is typically bound to serum proteins, mainly albumin. Free digoxin concentrations reflect approximately 80% of the active compound. Using the radioimmunoassay technique for measuring serum digoxin, it was found that patients who were given 0.25 mg. digoxin orally per day had a mean serum level of 0.83 +/- 0.06 ng. per ml. In patients given 0.5 mg. daily the mean level was 1.30 + - 0.14 ng. The therapeutic plasma levels are 0.7 to 2.0 ng/ml for digoxin. Individuals who exhibited electrocardiographic evidence of digoxin toxicity had a mean serum level of 2.81 +/- 0.21 ng. The majority of patients with high serum levels had evidence of impaired renal function, but also digitalis intolerance maybe an issue or interaction of glycosides with other drugs. Repeated measurements on the same patient on maintenance therapy showed little variation. To obtain dependable serum levels blood in adults should be drawn at least five hours after oral, and three hours after intravenous administration^{43,44}.

The situation during the pregnancy is even more complicated due to low molecular compounds - endogenous digitalis-like substances EDLS which cause increase naturesis. These EDLS are like cardiac glycosides and bind to cardiac glycoside-specific antibodies⁴⁵.

The serum of women in the third trimester of pregnancy demonstrates increased levels of this digoxin-like immunoreactive substance(s)⁴⁶.

Digoxin-like immunoreactive substance (s), are also present in the placenta and are released into the fetal circulation and may play a role in placental control of fetal vascular tone ⁴⁷.

Digoxin-like immunoreactive substance(s) was isolated from sera and autopsy-derived tissue obtained from premature and full-term neonates. The highest tissue level of DLIS was in the small bowel followed by the adrenal, gallbladder and liver. Of the fluids examined, meconium had the highest level of DLIS. Preparative high performance liquid chromatography fractionation of cord blood generated at least six different fractions of these substances ⁴⁸.

One of the concern to use digoxin for therapeutic purpose is the possibility of its toxicity. However since 70 ties there is known antidotum such as digoxin-specific antibody fragments (Fab) for treatment of digitalis intoxication ^{49,50,51}. However even despite the lack of Fab the proper cardiac care of intoxicated patient may by crucial and life saving ⁵²

With our present knowledge about digoxin and the development of prenatal echocardiography, and with reference to its pioneer, the use of digoxin is still accepted in different cases of prenatal cardiac insufficiency in tertiary centers for fetal cardiology.

Prenatal cardiology is a rather new and growing field. The experiences of administering digoxin in pregnancy might cause a comeback of the digoxin golden era. We were not able to prove its advantages in fetal arrhythmias comparing with other problemes and heart insufficiency (Table 4). Our observations may not be as important as those of William Withering, but may nevertheless contribute to an interest in digoxin by foetal cardiologists who care for pregnant women. Alternatively, newer pharmaceutical preparations, now under development, might replace digoxin as the preferred medication for foetuses with cardiac disease.

CONCLUSIONS

Foetal cardiac insufficiency may appear due to different reasons (in normal heart anatomy or in heart defects, in normal sinus rhythm or due to foetal arrhythmias: tachycardias or severe bradycardia) and may be a cause of intrauterine demise. So far, we do not have strong evidence that digoxin treatment may prevent foetal death or prematurity. More research is needed to ascertain if the prolonging of pregnancy resulted from digoxin treatment or if improvement in foetal circulatory insufficiency was influenced by spontaneous regression of foetal cardiac symptoms.

References

1. Herman Z. Medicine of the positive inotropic activity. Pharmacology. Basics of pharmacology. PZWL . State Institutions of Medical Publishers]. 1998, 542-551.

2. Giec L, Herman ZS. Pharmacotherapy of Circulatory System Diseases. PZWL, State Institutions of Medical Publishers, 1987

3. Ishikawa S, Yin J, Maeda H, Satoh S, Takeuchi A, Yasui H, Koyanagi T, Nakano H. Successful Intrauterine Digoxin Therapy for Fetal Complete. Atrioventricular Block with Endocardial Cushion Defect. Fukuoka Igaku Zasshi. 1992, 83 (7) 315-318

4. Koike T, Minakami H, Shiraishi H, Ogawa S, Matsubara S, Honma Y, Satol I. Digitalization of the Mother in Treating Hydrops Fetalis in Monochorionic. Twin with Ebstein's Anomaly. J Perinat Med. 1997, 25 (3), 295-297

5. Hsieh YY, Lee CC, Chang CC, Tsai HD, Yeh LS, Tsai CH. Successful Prenatal Digoxin Therapy for Ebstein's Anomaly with Hydrops Fetalis. J. Reprod Med. 1998, 43(8), 710-712

6. Brackley KJ, Ismail KM, Wright JG, Kilby MD. The Resolution of Fetal Hydrops Using Combined Maternal Digoxin and Dexamethasone Therapy in a Case of Isolated Complete Heart Block at 30 Weeks Gestation. Fetal Diagn Ther. 2000, 15(6), 355-358

7. Respondek-Liberska M, Jarosik K, Janiak K, Sysa A, Kowalska-Koprek U,Wilczyński J, Stańczyk J. Outcome Offetuses with Tachyarrhythmias >200/ min - Bicenter Łódź Study. Polish Journal of Cardiology, 2006, 8(1), 35-39

8. Patel D, Cuneo B, Viesca R, Rassanan J, Leshko J, Huhta J. Digoxin for the Treatment of Fetal Congestive Heart Failure with Sinus Rhythm Assessed by Cardiovascular Profile Score. Journal of Maternal-Fetal and Neonatal Medicine 2008, 21 (7): 477-82

9. Radzymińska-Chruściel B, Respondek-Liberska M. Monitoring of Fetus Echocardiography with Critical Valvular Aortic Stenosis. Ultrasonography 2008, 8(1), 43

10. Pradhan M, Dalal A, Kapoor A, Kumar S, Manisha R.: Fetal Left Ventricular Diverticulum Presenting as Dysrhythmia: Diagnosis and Management. Fetal Diagn Ther. 2008, 23(1),10-14

11. Śliwa J, Respondek-Liberska M, Maroszyńska I, Krasomski G. Ebstein's Malformation in the Fetus with Cardiomegaly. To Treat or to Observe? Ginekol Pol. 2010, 81(2),135-139

12. Sokol V, Juras J, Malćić, Blajić J, Ivaniśević M. Digoxin and Amiodaron in fetal sustained supraventriclar tachycardia and nonimmune hydrops. Gynaecol Perinatal. 2011, 20 (1),44-47

13. Jaeggi E.T, Carvalho J.S, De Groot E, Api O, Clur S.B, Rammeloo L, McCrindle B.W, Ryan G, Manlhiot C, Blom N.A. Comparison of Transplacental Treatment of Fetal Supraventricular Tachyarrhythmias With Digoxin, Flecainide, and Sotalol. Circulation. 2011, 124, 1747-1754

14. Hirose A, Maeno Y, Suda K, Fusazaki N, Kado H, Matsuishi T.Serial Hemodynamic Assessment Using Doppler Echocardiography in a Fetus with Left Ventricular Aneurysm Presented as Fetal Hydrops. J Perinatology 2013,33(6), 486-489

15. Dayton JD, Carroll SJ, Horowitz JM, Flynn PA, Chasen ST. Maternal and fetal digoxin levels in the treatment of fetal supraventricular tachycardia. Ultrasound Obstet Gynecol. 2014, 44,146

16. DeJong S, Salmanian B, Shamshirsaz AA, Ruano R. Perinatal Management of Fetal Supraventricular Tachycardia Complicated by Maternal Pertussis.. BMJ. 2015

17. Wilkins W, Kendall M.J, Wade O. Wiliam Withering and Digitalis 1785-1985. British Med Journal. 1985, 290, 7-8

18. Ahmed A, Aronow W, Fleg J.: Predictors of Mortality and Hospitalization in Women with Heart Failure in the Digitalis Investigation Groups Trial. Am J Ther. 2006 ,13 (4), 325-331

19. Kerenyi TD, Gleicher N, Meller J, Brown E, Steinfeld L, Chitkara U, Raucher H. Transplancental cardioversion of intrauterine supraventricular tachycardia with digitalis. Lancet 1980, 2,393-394

20. Kleinman CS, Donnerstein RL, DeVore GR, Jaffe CC, Lynch DC, Berkowitz RL, Talner NS, Hobbins JC. Fetal Echocardiography for Evaluation of in Utero Congestive Heart Failure. N Engl J Med. 1982, 306(10), 568-575

21. Jaeggi E, Fouron J, Fournier A, van Doesburg N, Drblik SP, Proulx F. Ventriculo-atrial Time Interval Measured on M Mode Echocardiography; a Determining Element in Diagnosis, Treatment and Prognosis of Fetal Supraventricular Tachycardia. Heart 1998, 79,582-587

22. Fouron J, Proulx F, Miró J, Gosselin J. Doppler and M-mode Ultrasonography to Time Fetal Atrial and Ventricular Contractions. Obstet Gynecol. 2000, 96,732-736

23. DeLia J, Emery MG, Shoafor S, Jennison T. Twin transfusion syndrome: Successful in utero treatment with digoxin. Int J Gynaecol Obstet. 1985,23,197-201

24. Arabin B, Laurim RN, van EyckJ, Nicolaides KH. Treatment of twin-twin transfusion syndrome by laser and digoxin. Fetal Diagn Ther. 1998, 13, 141-146

25. Simpson J. Fetal arrhythmias. In: Textbook of fetal cardiology. Ed. Allan L, Hornberger L, Sharland G. Londyn: Greenwich Medical Media. 2000, 423-437

26. Azancot-Benisty A, Jacqz-Aigrain E, Guirgis NM, Decrepy A, Oury JF, Blot P. Clinical and Pharmacologic Study of Fetal Supraventricular Tachyarrhythmias. J Pediatr. 1992, 121, 608-613

27. Respondek-Liberska M. Echocardiography and Fetus Cardiology. Makmed, Gdańsk, 1998

28. Fouron J. Fetal Arrhythmias: the Saint-Justine Hospital Experience. Prenat Diagn. 2004, 24,1068-1080

29. Simpson J, Sharland G. Fetal Tachycardias: Management and Outcome of 127 Consecutive Cases. Heart 1998, 79: 576-581

30. Parilla B, Strasburger J, Sokol M. Fetal Supraventricular Tachycardia Complicated by Hydrops Fetalis: a Role for Direct Fetal Intramuscular Therapy. Am J Perinatology. 1996, 13, 483-486

31. Kleinman C, Copel J. Direct Fetal Therapy for Cardiac Arrhythmias: Who, What, When, Where, Why and How? Ultrasound Obstet Gynecol. 1991,1, 158-160

32. Dangel J, Roszkowski T, Bieganowska K, Kubicka K, Ganowicz J. Adenosine Triphosphate for Cardioversion of Supraventricular Tachycardia in Two Hydropic Fetuses. Fetal Diag Therapy. 2000, 15, 326-330Current Status of Knowledge Concerning the Prenatal Therapy. Opinion

33. of the Group of Experts of PTG. In: The Recommendations of Polish Gynaecological Association 2003- 2007. Gynaecology after Diploma 2008, 108-141

34. Hamela-Olkowska A, Szymkiewicz-Dangel J. Tachyarrhythmia by Fetus – Current Knowledge. Ginekol Pol. 2010, 81, 844-850

35. Respondek-:iberska M, Szeligowski M, Wilczyński J, Oszukowski P, Szaflik K, Krasomski G, Pertyński T. Digoxin Therapy of Fetus. Arch Perinat Med 1996,1,31-36

36. ShartonML, Irani WN, Hall SA, Marcoux LG, Page RL, Grayburn PA, Eichhorn EJ. Does digoxin provide additional hemodynamic and autonomic benefit at higher doses in patients with mild to moderate heart failure and normal sinus rhythm? J Am Coll Cardiol 1997, 29,1206-1213

37. Cuneo BF, Lee M, Roberson D, Niksch A, Ovadia M, Parilla BV, Benson DW.: A management strategy for fetal immune-mediated atrioventricular block. J Matern Fetal Neonatal Med. 2010, 23 (12), 1400-1405

38. Wiggins JW Jr, Bowes W, Clewell W, Manco-Johnson M, Manchester D, Johnson R, Appareti K, Wolfe RR. Echocardiographic diagnosis and intravenous digoxin management of fetal tachyarrhythmias and congestive heart failure. Am J Dis Child. 1986, 140 (3), 202-204

39. Mielke G, Steil E, Gonser M. Prenatal diagnosis of idiopathic stenosis of the ductus arteriosus associated with fetal atrial flutter. Fetal Diagn Ther. 1997, 12 (1), 46-49

40. Zhou KY, Hua YM, Zhu Q. Transplacental digoxin therapy for fetal atrial flutter with hydrops fetalis.World J Pediatr. 2012, 8 (3), 275-277

41. Strizek B, Berg C, Gottschalk I, Herberg U, Geipel A, Gembruch U. High-dose flecainide is the most effective treatment of fetal supraventricular tachycardia. Heart Rhythm. 2016, 13(6), 1283-1289

42. Itoh S, Tanaka C, Nakamura Y,Yoshida K, Mitsuhashi N, Takeuchi H, Kuwabara Y. Prenatal management of fetal cardiac tumors. Two case reports. Fetal Diagn Ther.1996, 11(5), 361-365

43. Hoeschen RJ, Proveda V. Serum digoxin by radioimmunoassay. Can Med Assoc J. 1971,105(2), 170-173

44. Bodem G. Radioimmunological estimation of cardiac glycoside concentration in the plasma. Prakt Anaesth. 1976,11(2),97-100

45. Fürst B1, Luckner M. EDLS (endogenous digitalis-like substance(s), detection, chemistry, and physiologic function. Pharmazie. 1988,43(11),744-748

46. Kerkez SA1, Poston L, Wolfe CD, Quartero HW, Carabelli P, Petruckevitch A, Hilton PJ. A longitudinal study of maternal digoxin-like immunoreactive substances in normotensive pregnancy and pregnancy-induced hypertension. J Obstet Gynecol. 1990,162(3),783-787

47. Di Grande A1, Boura AL, Read MA, Malatino LS, Walters WA. Release of a substance from the human placenta having digoxin-like immunoreactivity. *Clin Exp Pharmacol Physiol.* 1993, 20(9) ,603-607

48. Seccombe DW1, Pudek MR, Humphries KH, Matthewson B, Taylor GP, Jacobson BE, Whitfield MP. A study into the nature and organ source of digoxin-like immunoreactive substance(s) in the perinatal period. Biol Neonate. 1989.56(3),136-146

49. Schmitt K1, Tulzer G, Häckel F, Sommer R, Tulzer W. Massive digitoxin intoxication treated with digoxin-specific antibodies in a child. Pediatr Cardiol.1994, 15(1), 48-49

50. Husby P1, Farstad M, Brock-Utne JG, Koller ME, Segadal L, Lund T, OhmOJ. Immediate control of life-threatening digoxin intoxication in a child by use of digoxin-specific antibody fragments (Fab). Paediatr Anaesth. 2003, 13(6), 541-549

51. Eyal D1, Molczan KA, Carroll LS. Digoxin toxicity: pediatric survival after asystolic arrest. Clin Toxicol.. 2005, 43(1), 51-54

52. Eyal D1, Molczan KA, Carroll LS. Digoxin toxicity: pediatric survival after asystolic arrest. Clin Toxicol.. 2005, 43(1), 51-54

Acknowledegement:

The authors would like to thank prof. R. Yanagihara from University of Honolulu for helpful criticism.

Work division:

Iwona Strzelecka: first draft, literature search

Katarzyna Zych-Krekora: first English revision, work with manuscript Maciej Słodki: work with manuscript

maciej Slouki. Work with manusch

Maria Respondek-Liberska: concept of the manuscript, literature search, pre-final version

Bettina Cuneo: work with manuscript and final version